

PARMA 3/09/2010

HOSPITAL: OSPEDALE MAGGIORE DI PARMA

DEPT.: VASCULAR SURGERY

PROCEDURE : INTVL. RADIOLOGY

OPERATORS: DR.LARINI, DRA MARCATO (RADIOLOGIST)

30 YEARS PATIENT WITH LARGE PSEUDO ANEURISM OF POSTEROR TIBIAL THIRD MEDIUM (BASE OF IMPLANTATION 5 MM) CAUSED BY AN EXTRANEAL TOOL IN A JOB ACCIDENT.

PROCEDURE IN FLOW FAVOUR POSITIONING THE STENT-GRAFT INSITU 3,9 PER 19 MM LOT 20100874

FINAL ANGIOGRAPHY : TOTAL EXCLUSION OF THE SAC

DAY AFTER : ECODOPPLER WITH GREAT FLOWS AND PATENCY .

FOLLOW-UP IN ONE MONTH.



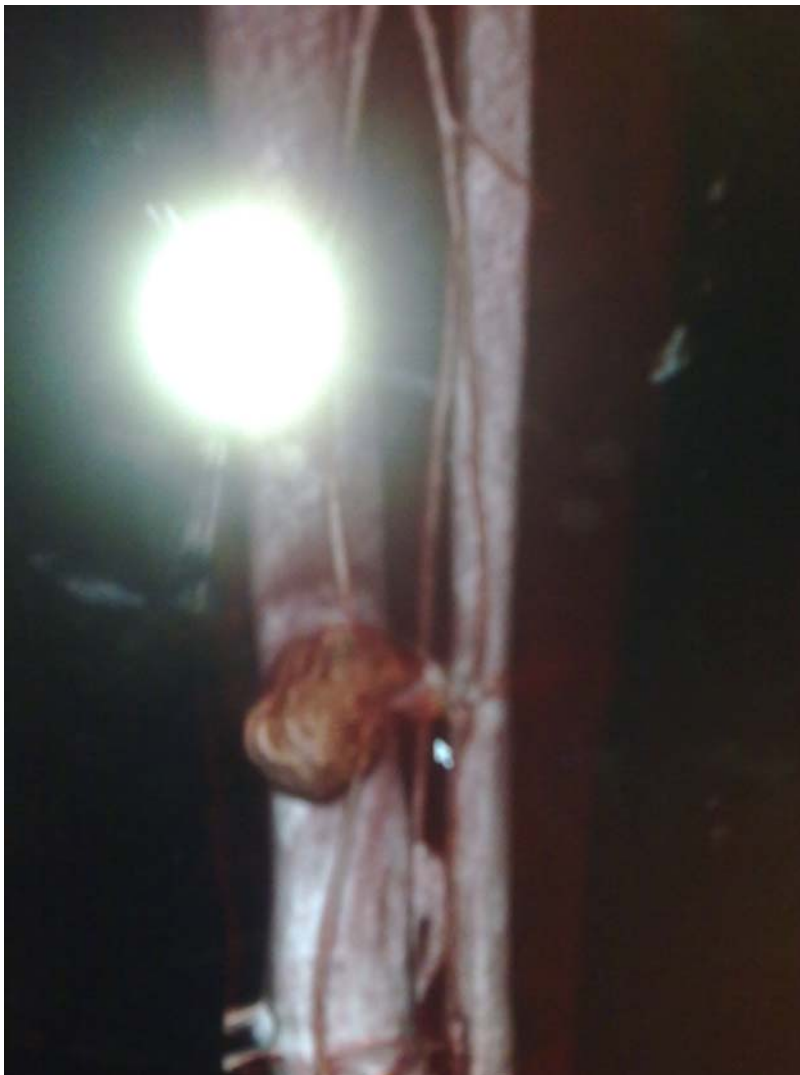

C
a
s
e
R
e
p
o
r
t
-
I
n
S
i
t
u
S
t
e
n
t
G
r
a
f
t

